# PHOTOBOOK

# SmartXide DOT Clinical Pictures

---



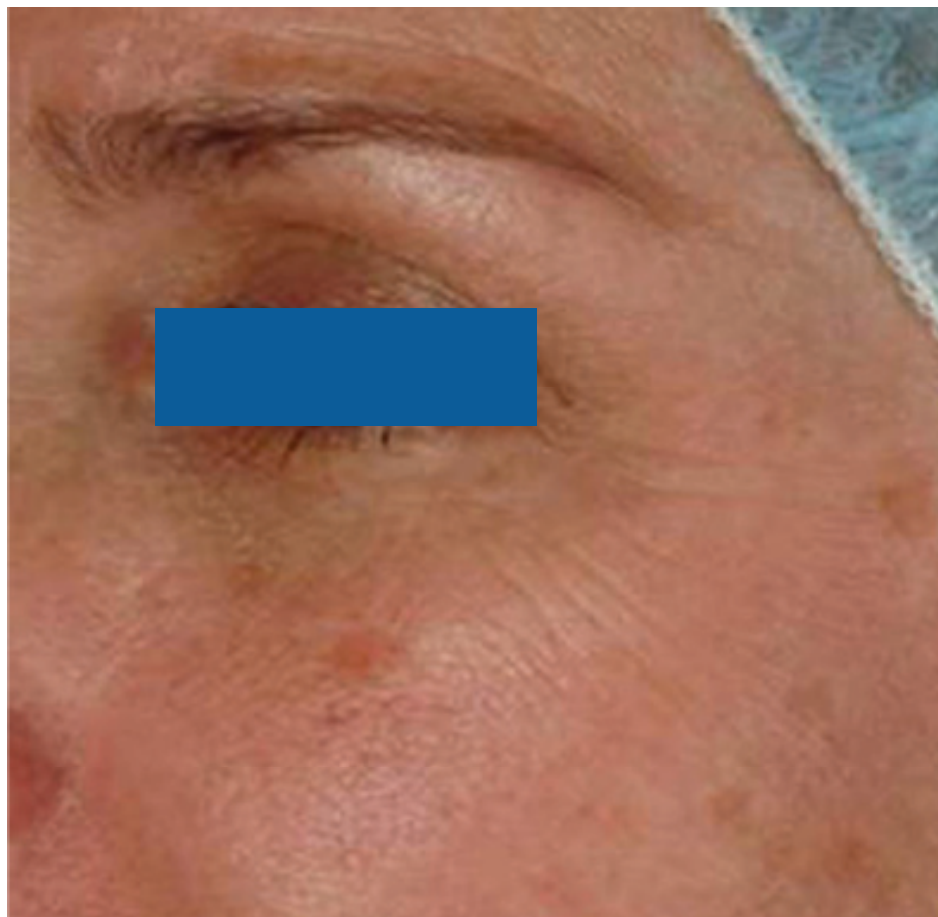

Before



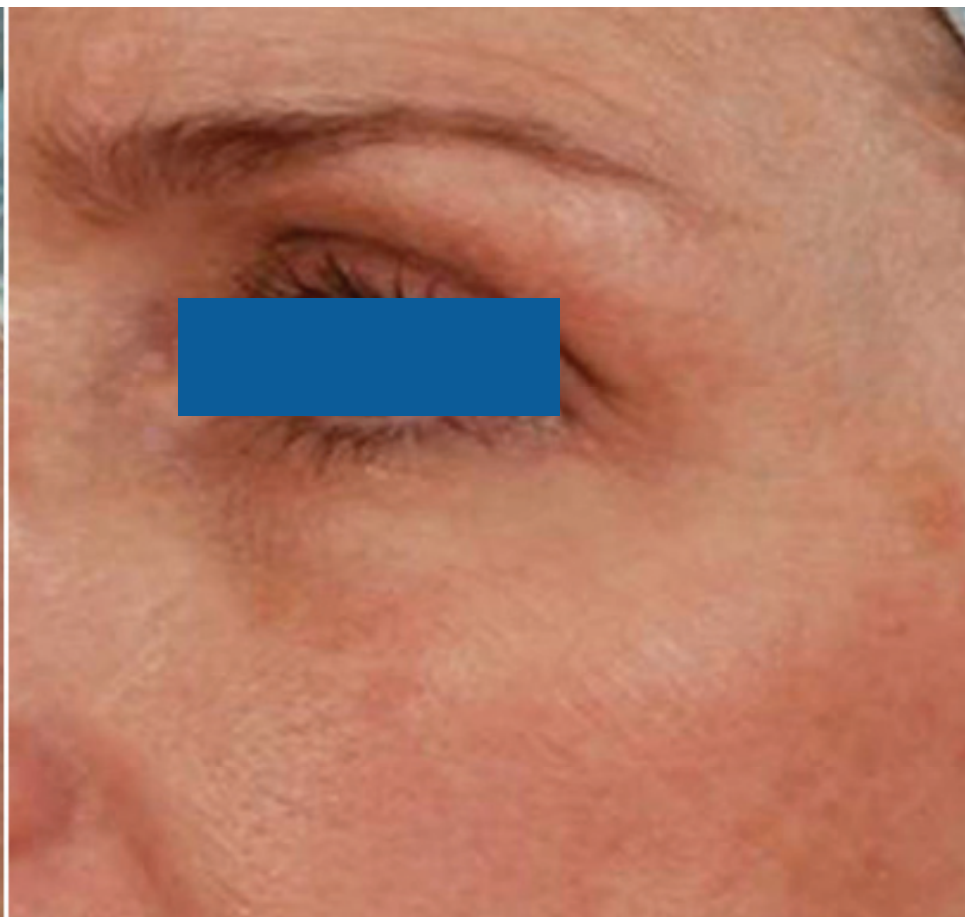

After

DOT Mode

# SmartXide DOT Clinical Pictures



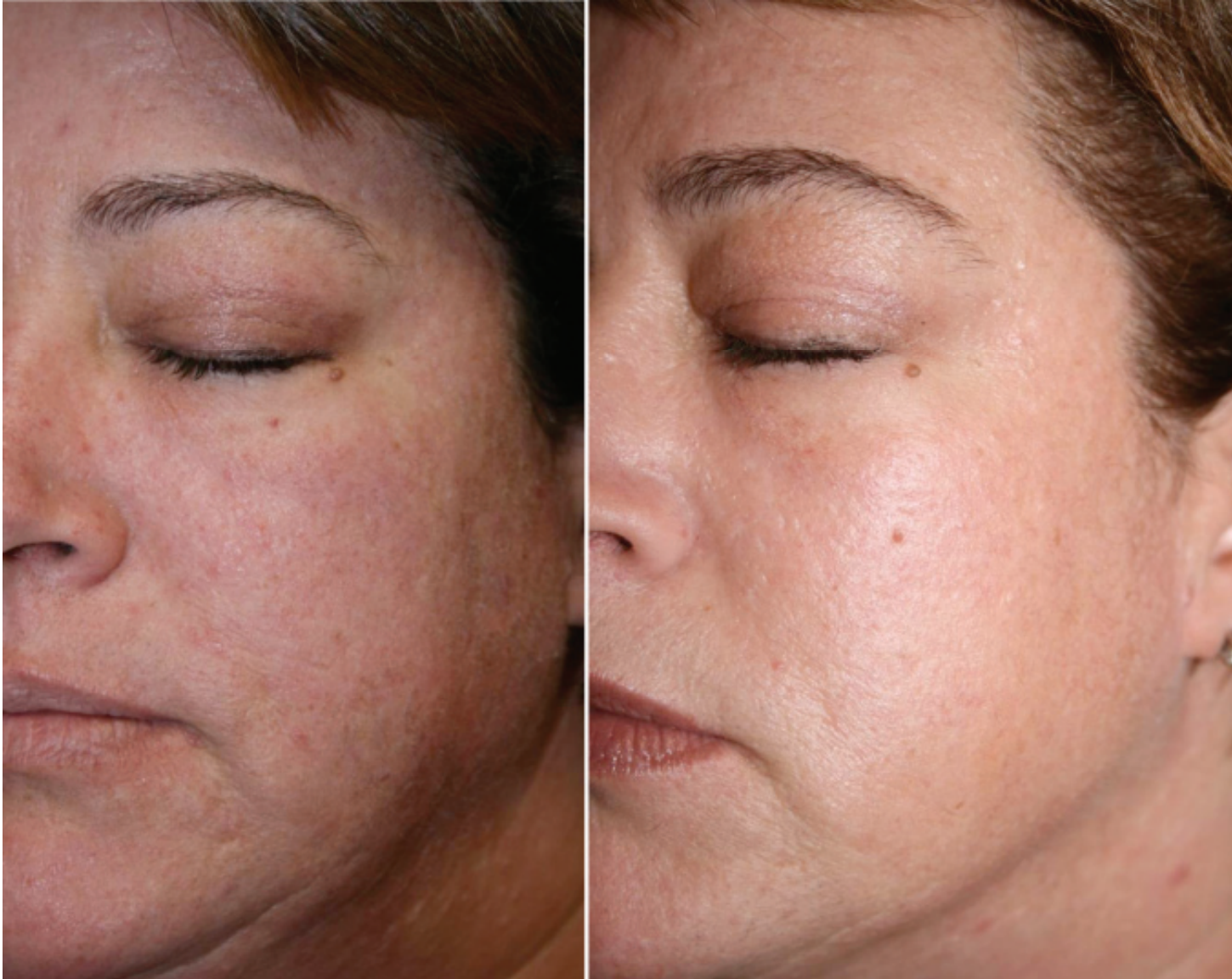

Before

After

DOT Mode



# SmartXide DOT Clinical Pictures

---



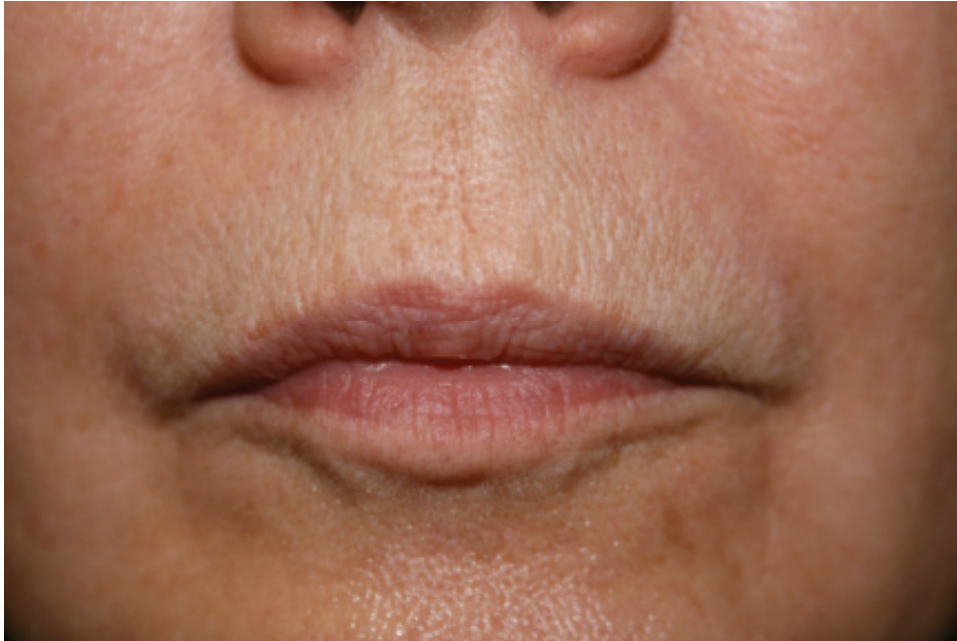

Before



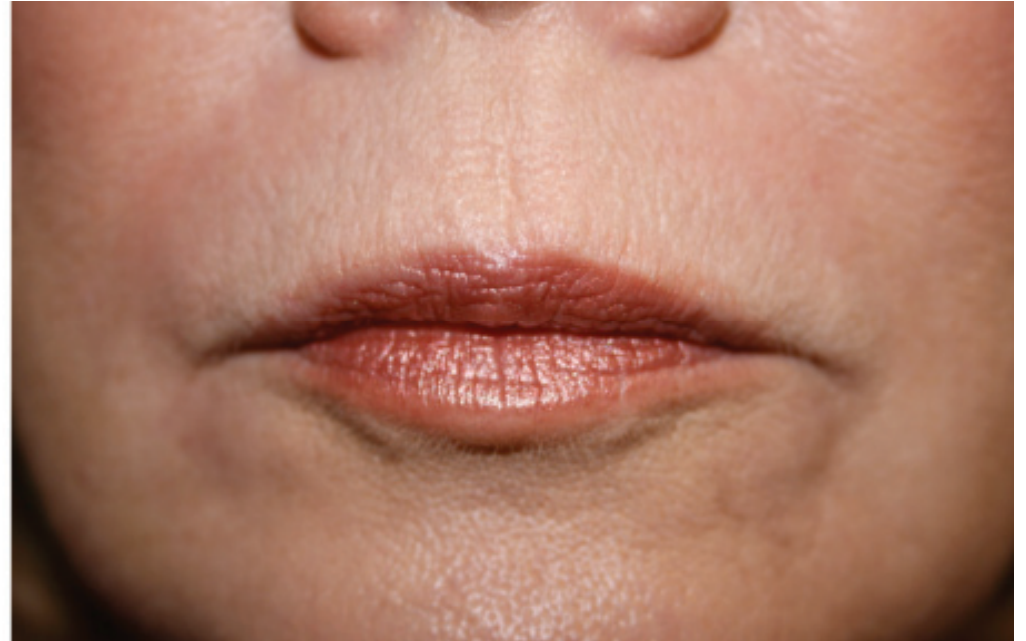

After

DOT Mode



# SmartXide DOT Clinical Pictures

---



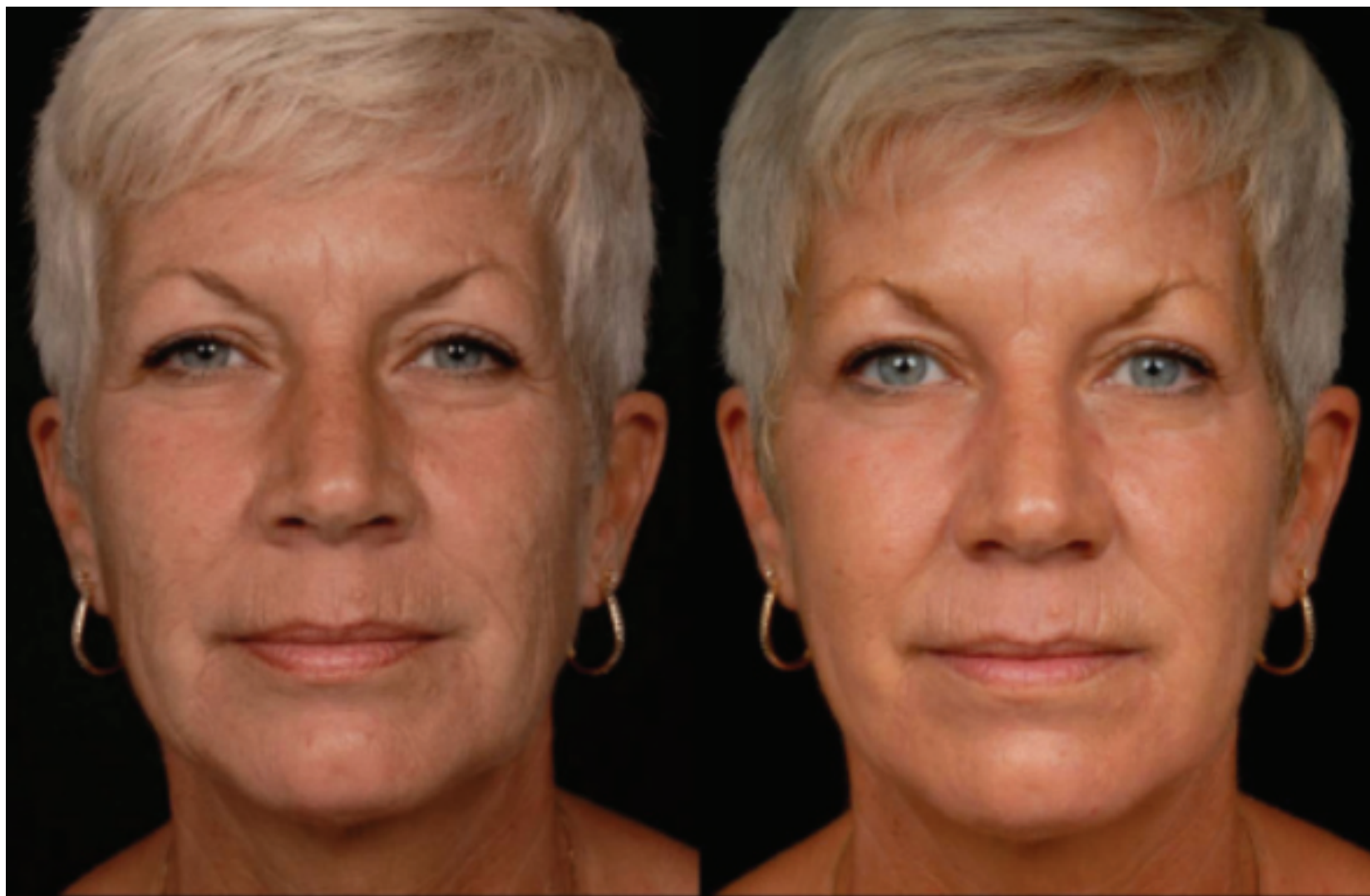

Before

After

DOT Mode

# SmartXide DOT Clinical Pictures

---



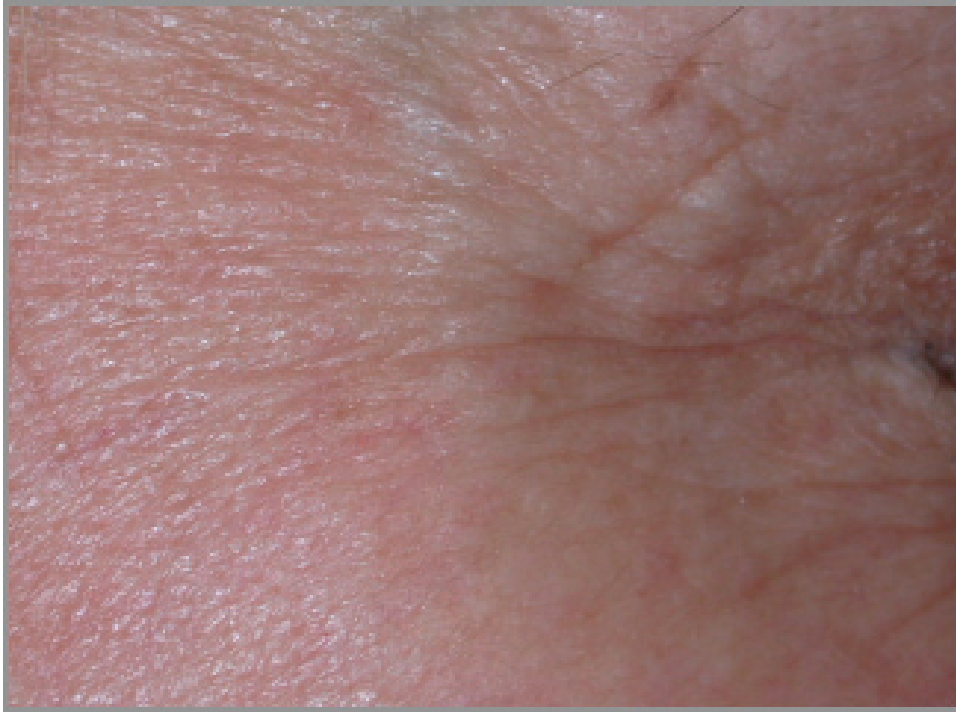

Before



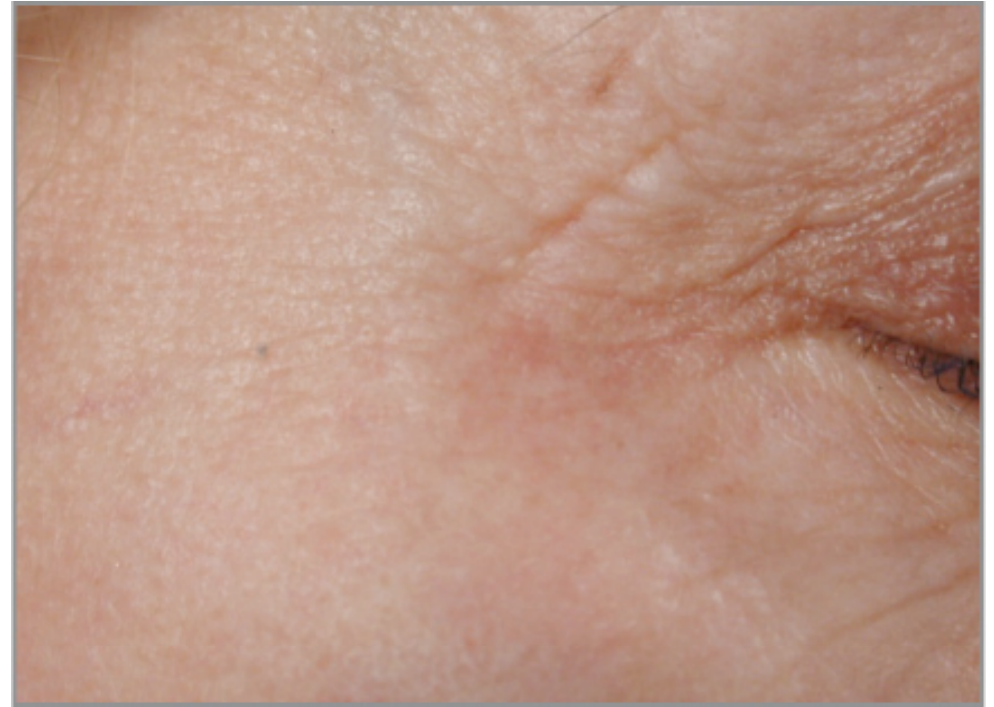

After

DOT Mode

# SmartXide DOT Clinical Pictures

---



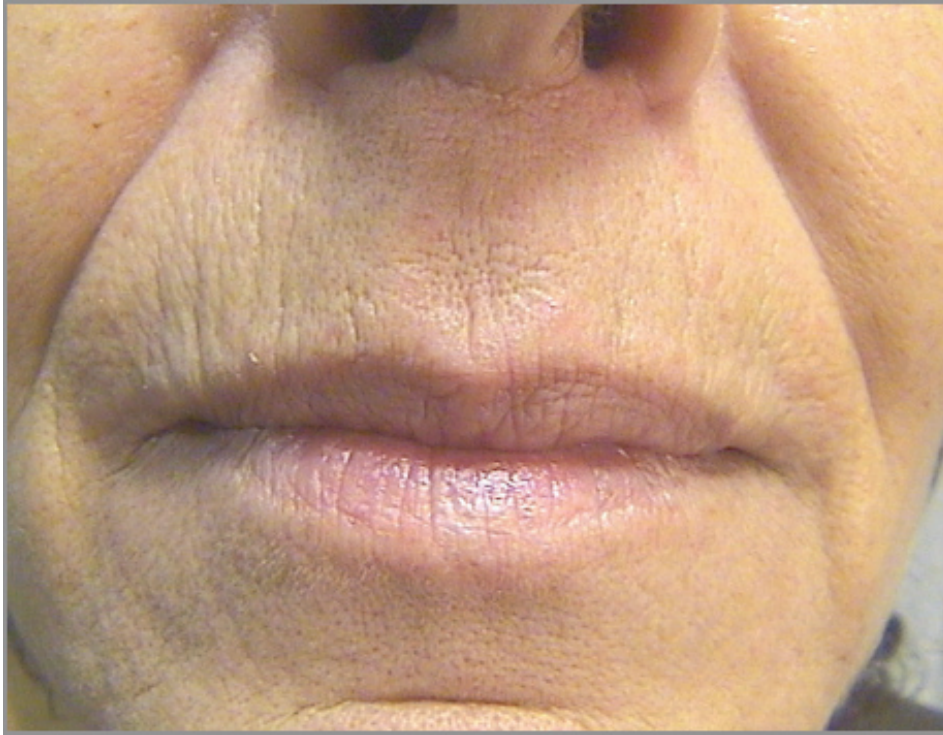

Before



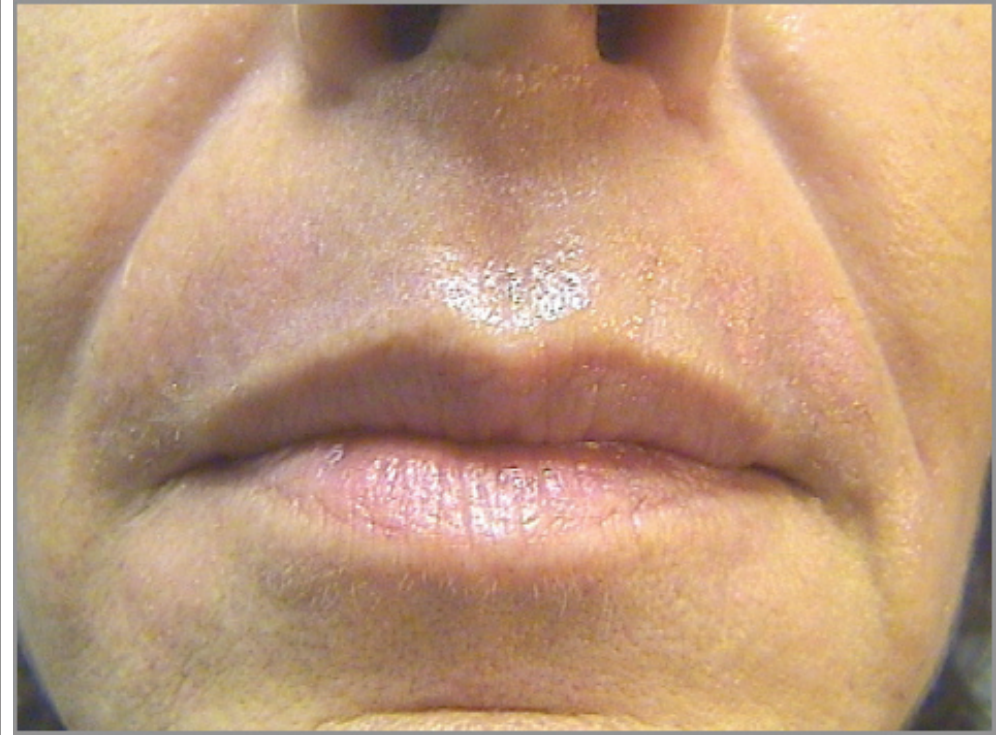

After

Ablative Resurfacing Mode



# SmartXide DOT Clinical Pictures

---



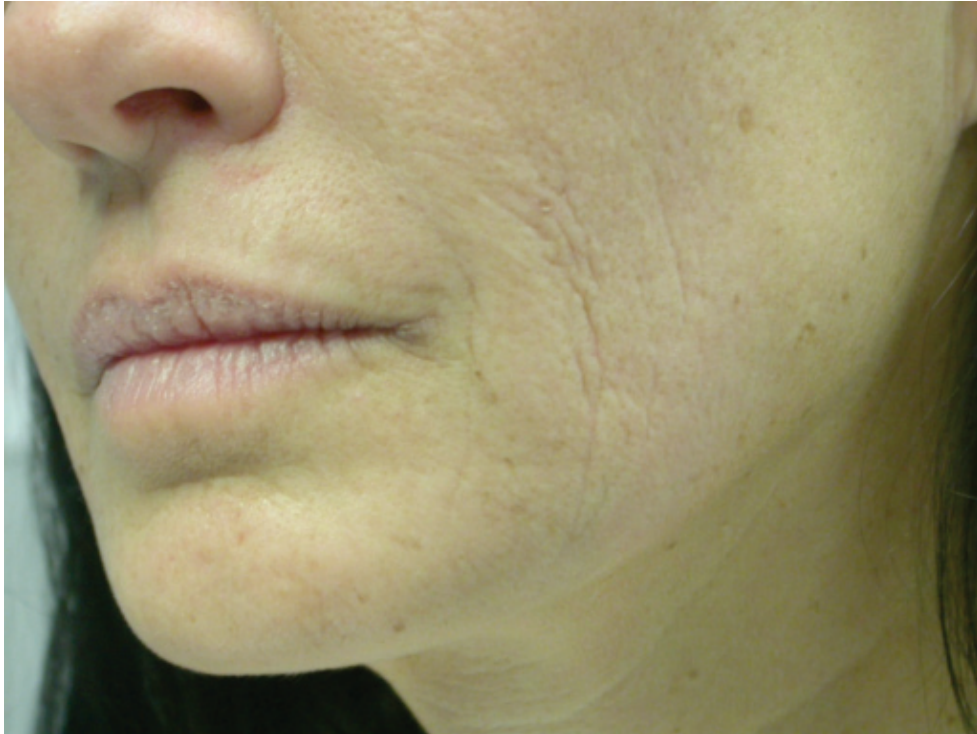

Before



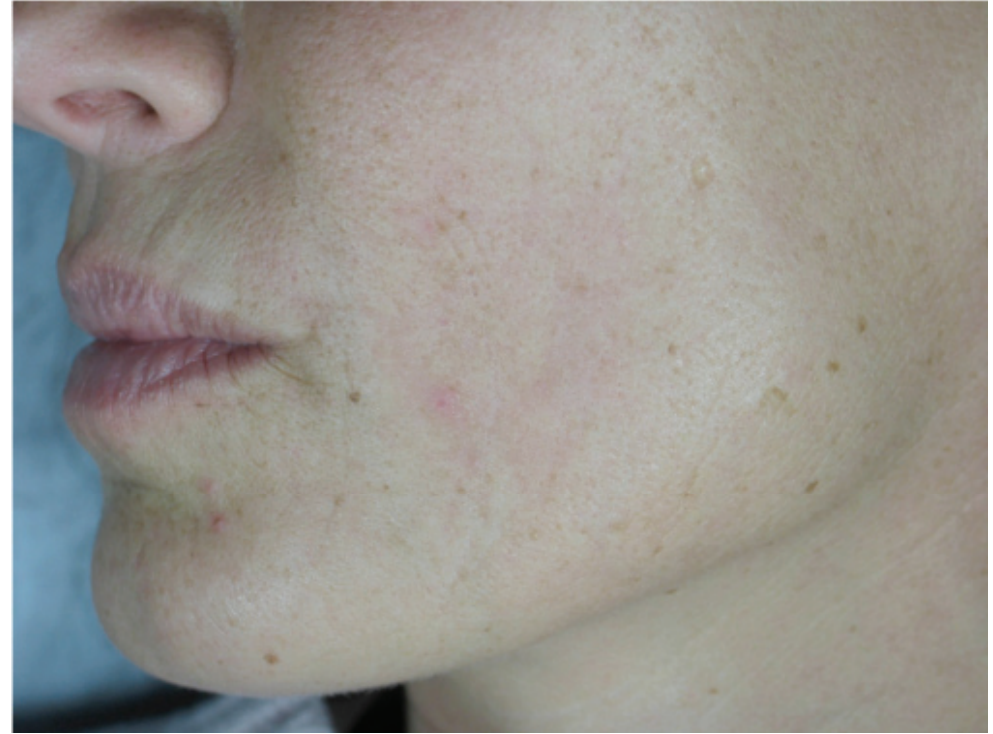

After

Ablative Resurfacing Mode

# SmartXide DOT Clinical Pictures

---



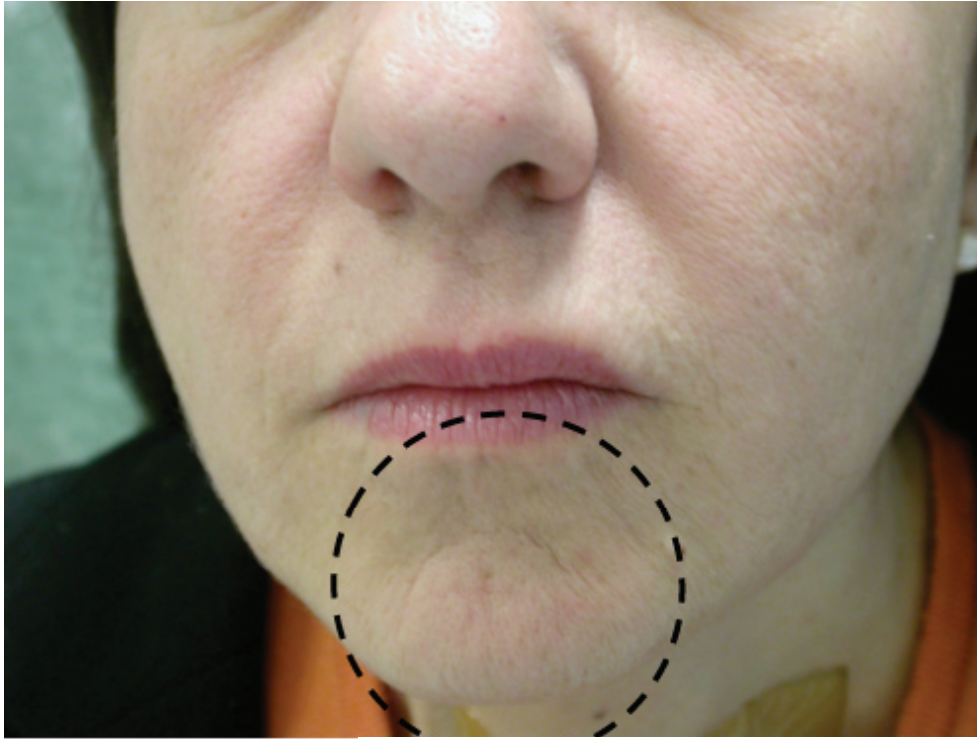

Before



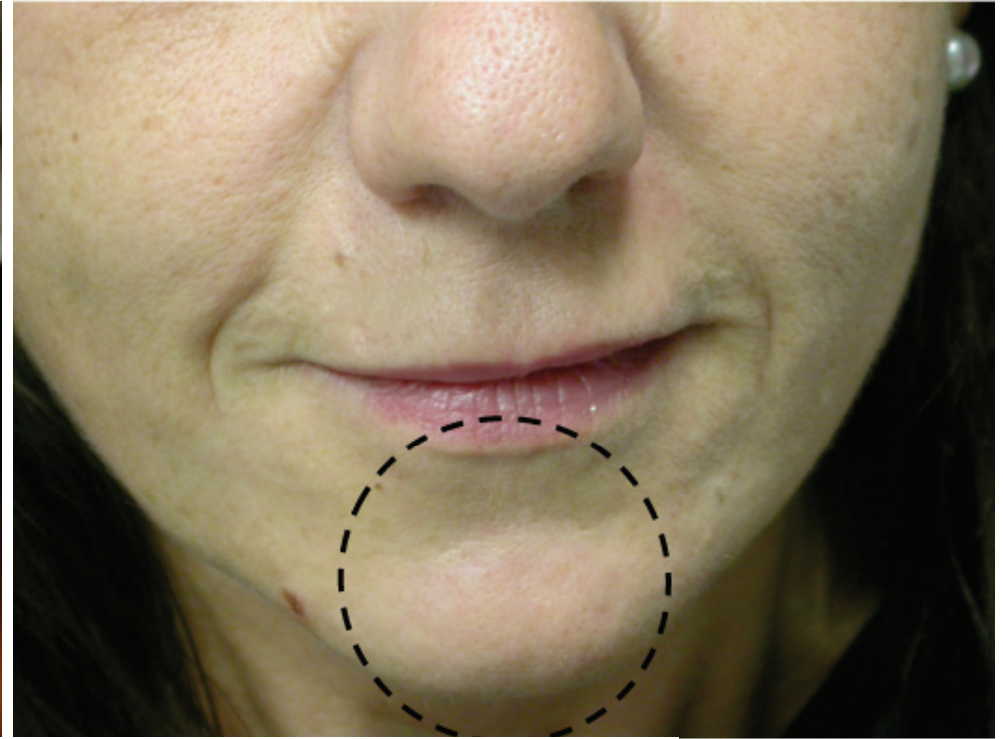

After

Ablative Resurfacing Mode

# SmartXide DOT Clinical Pictures

---



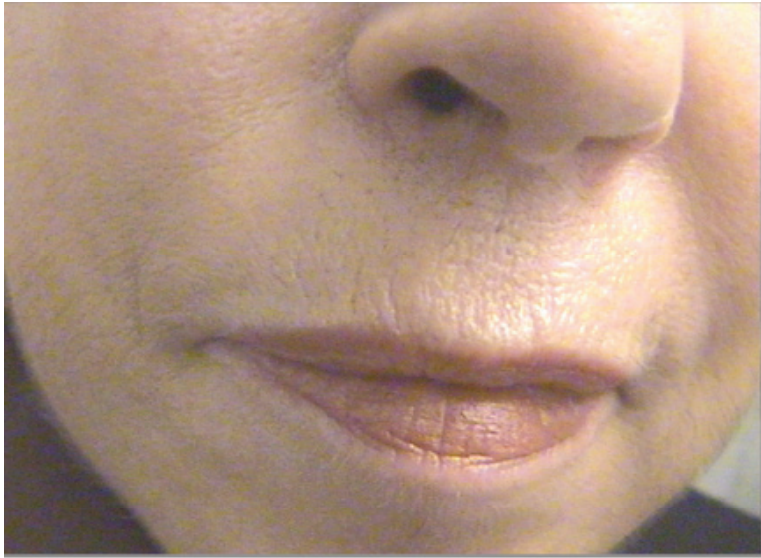

Before

Ablative Resurfacing Mode



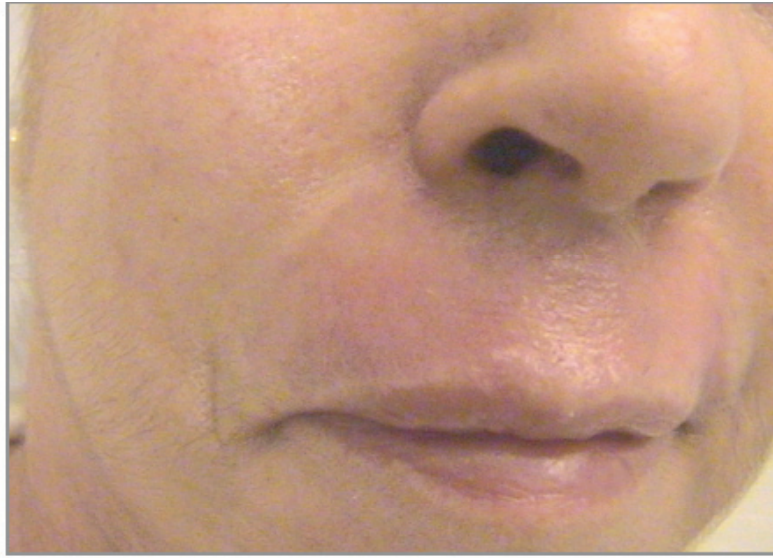

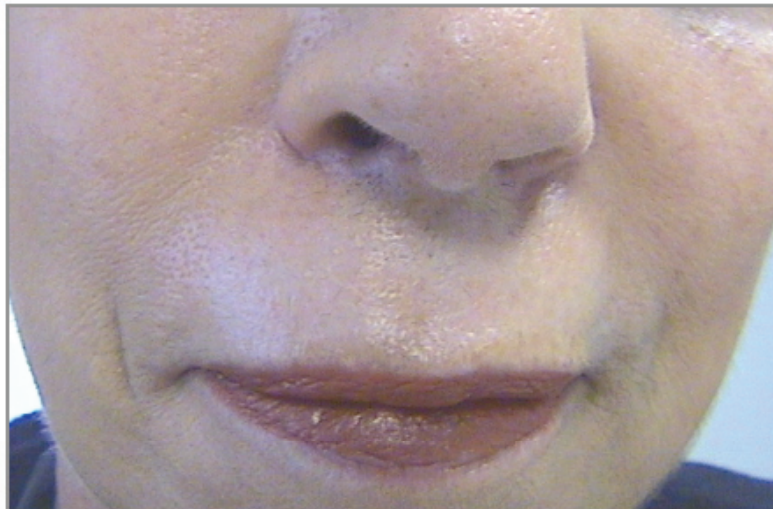

After



# SmartXide DOT Clinical Pictures

---



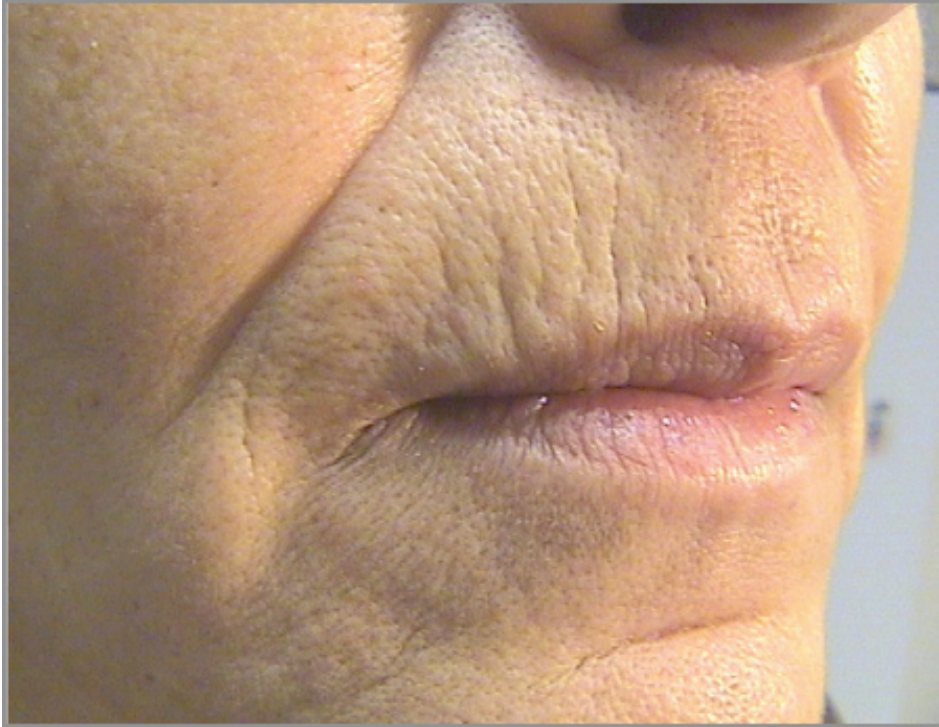

Before



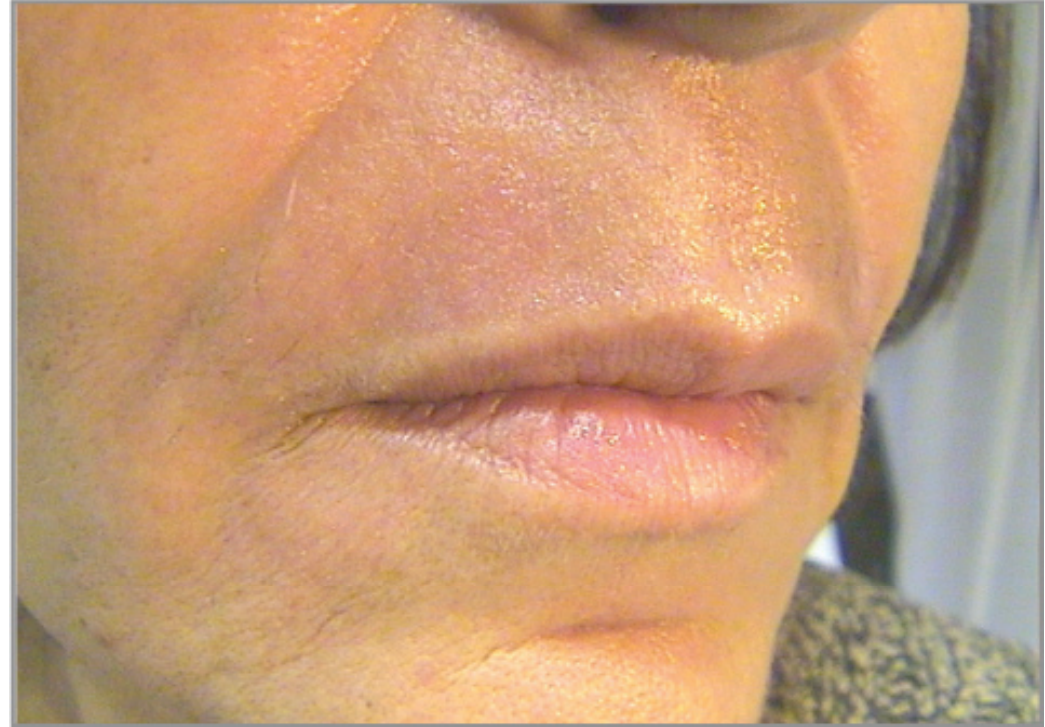

After

Ablative Resurfacing Mode

# SmartXide DOT Clinical Pictures

---



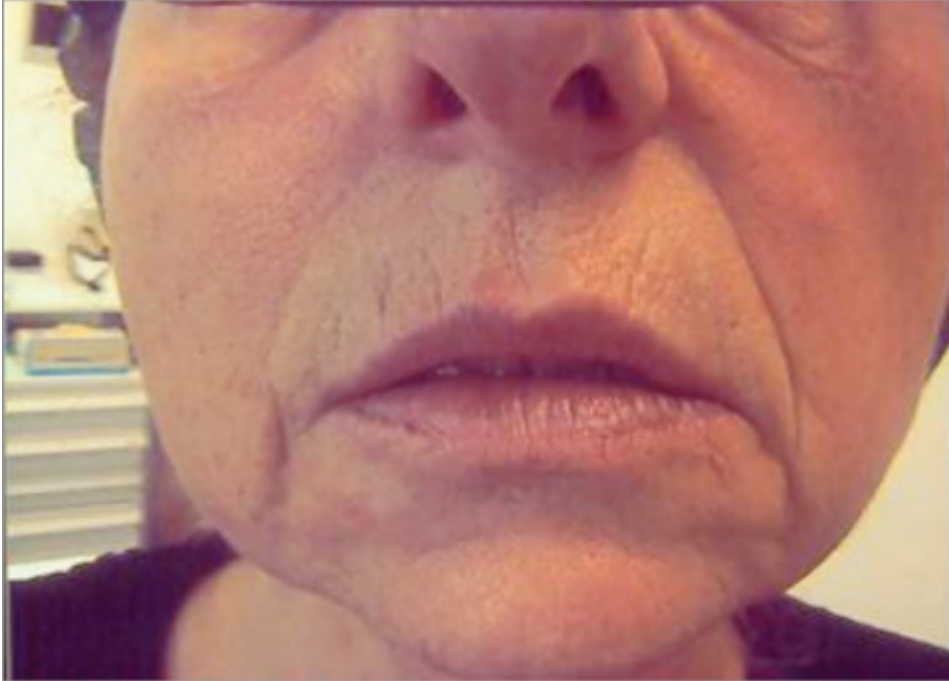

Before



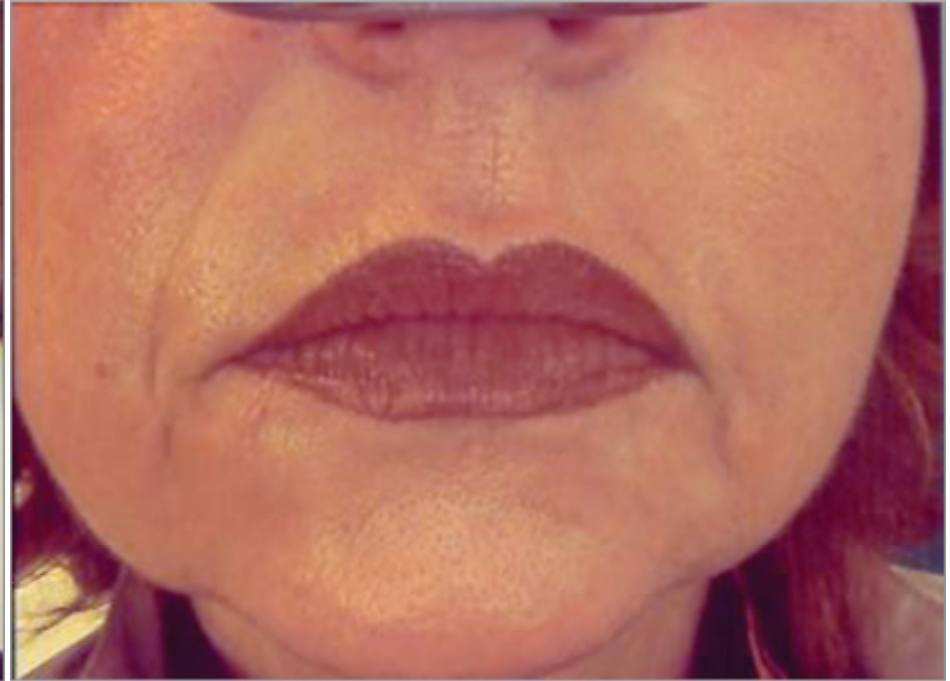

After

Ablative Resurfacing Mode

# SmartXide DOT Clinical Pictures

---



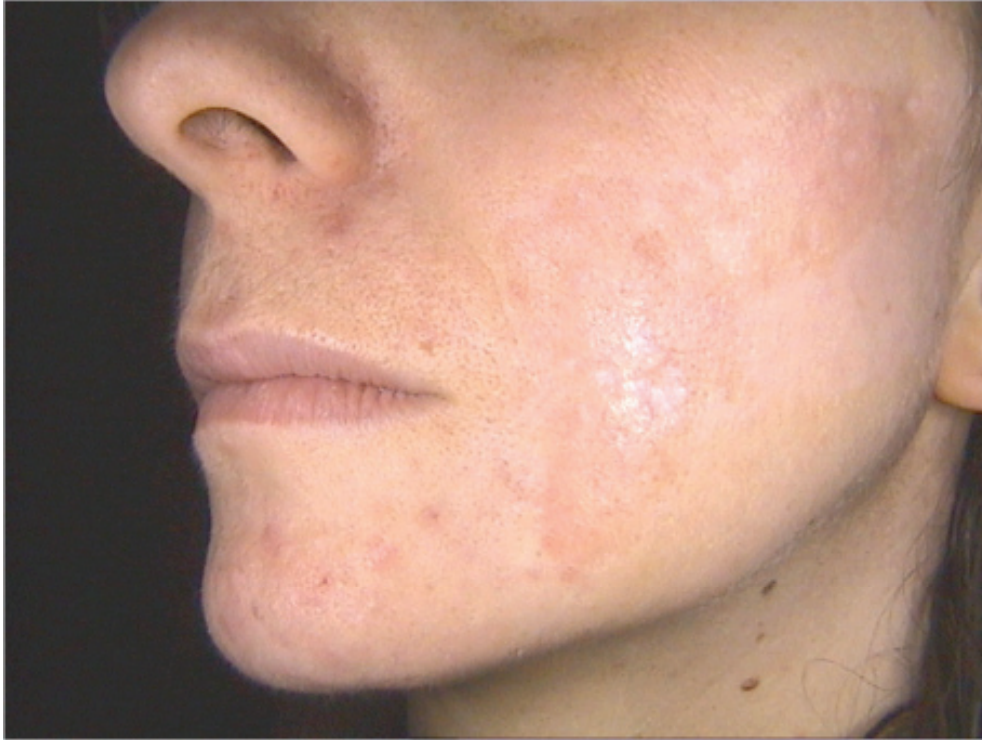

Before



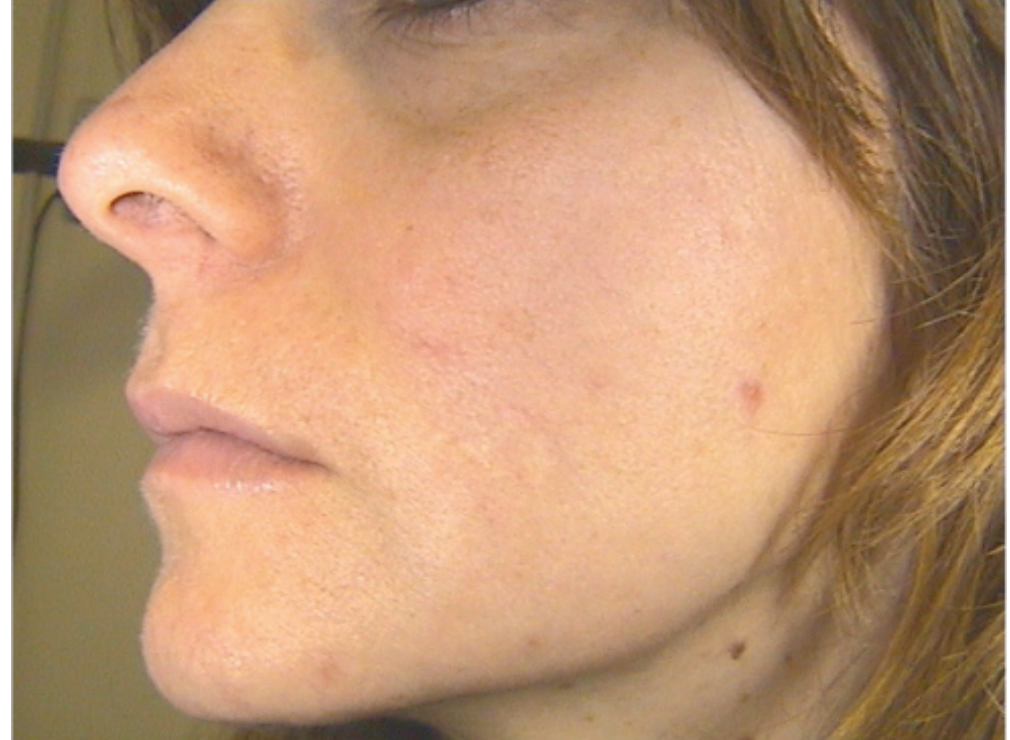

After

Ablative Resurfacing Mode

# SmartXide DOT Clinical Pictures

---



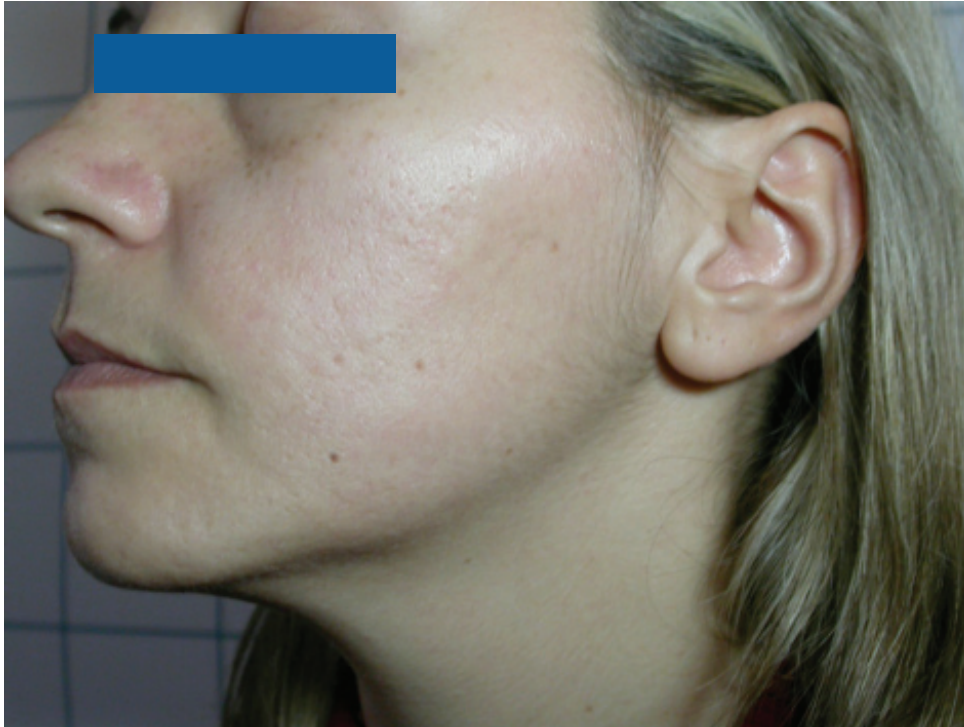

Before



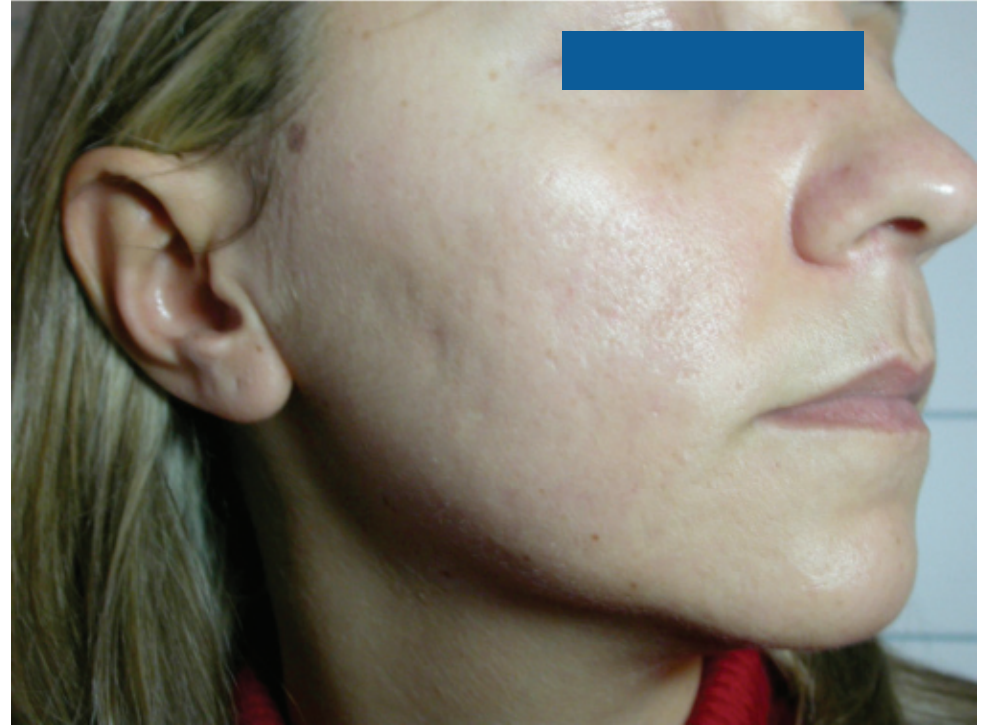

After

Ablative Resurfacing Mode

# SmartXide DOT Clinical Pictures

---



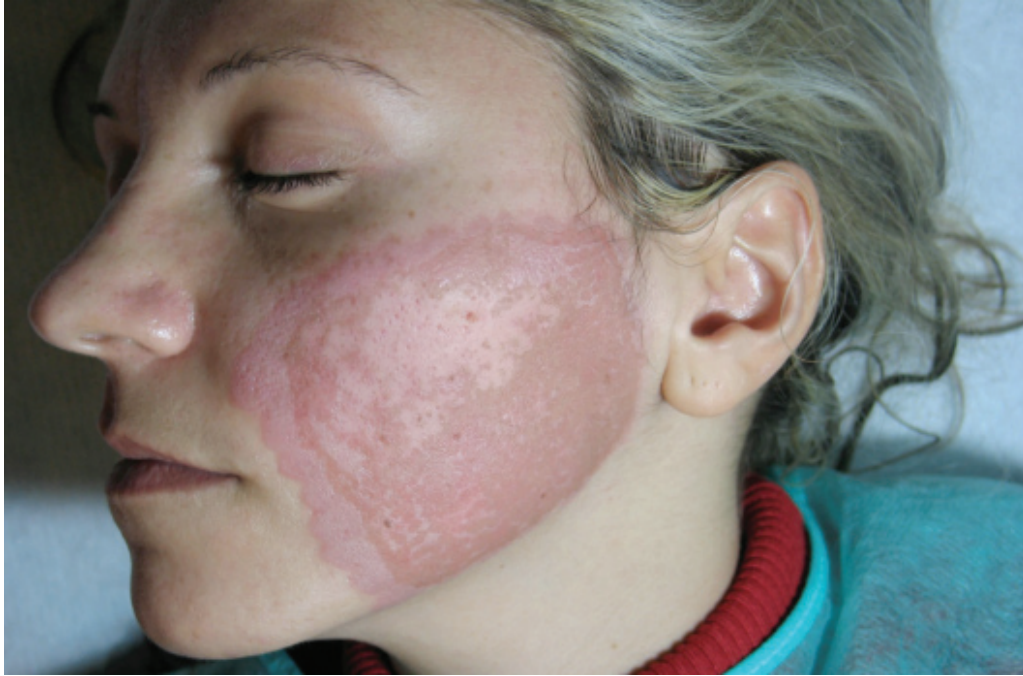

Before



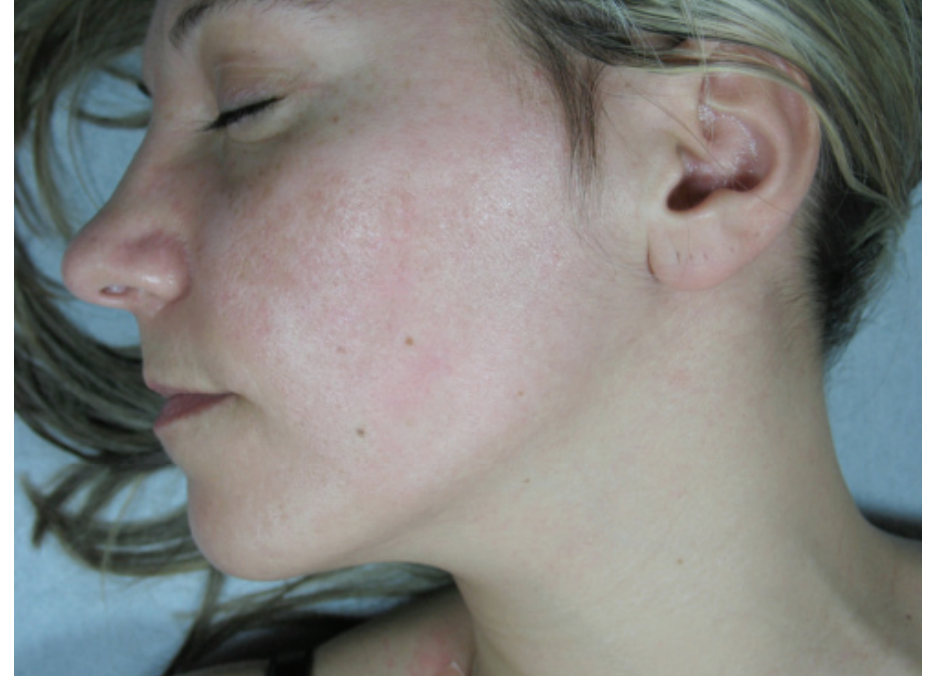

After

Ablative Resurfacing Mode



# SmartXide DOT Clinical Pictures

---



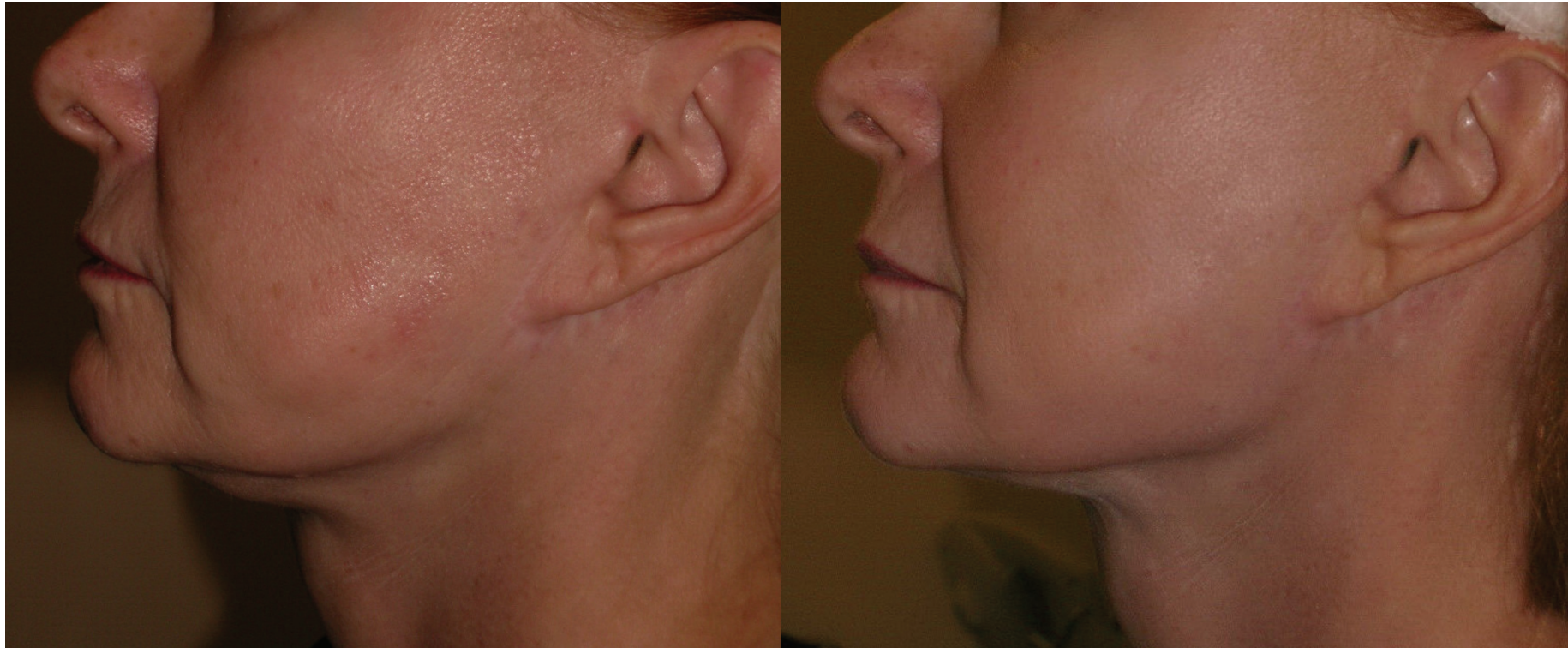

Before

After



# SmartXide DOT Clinical Pictures

---



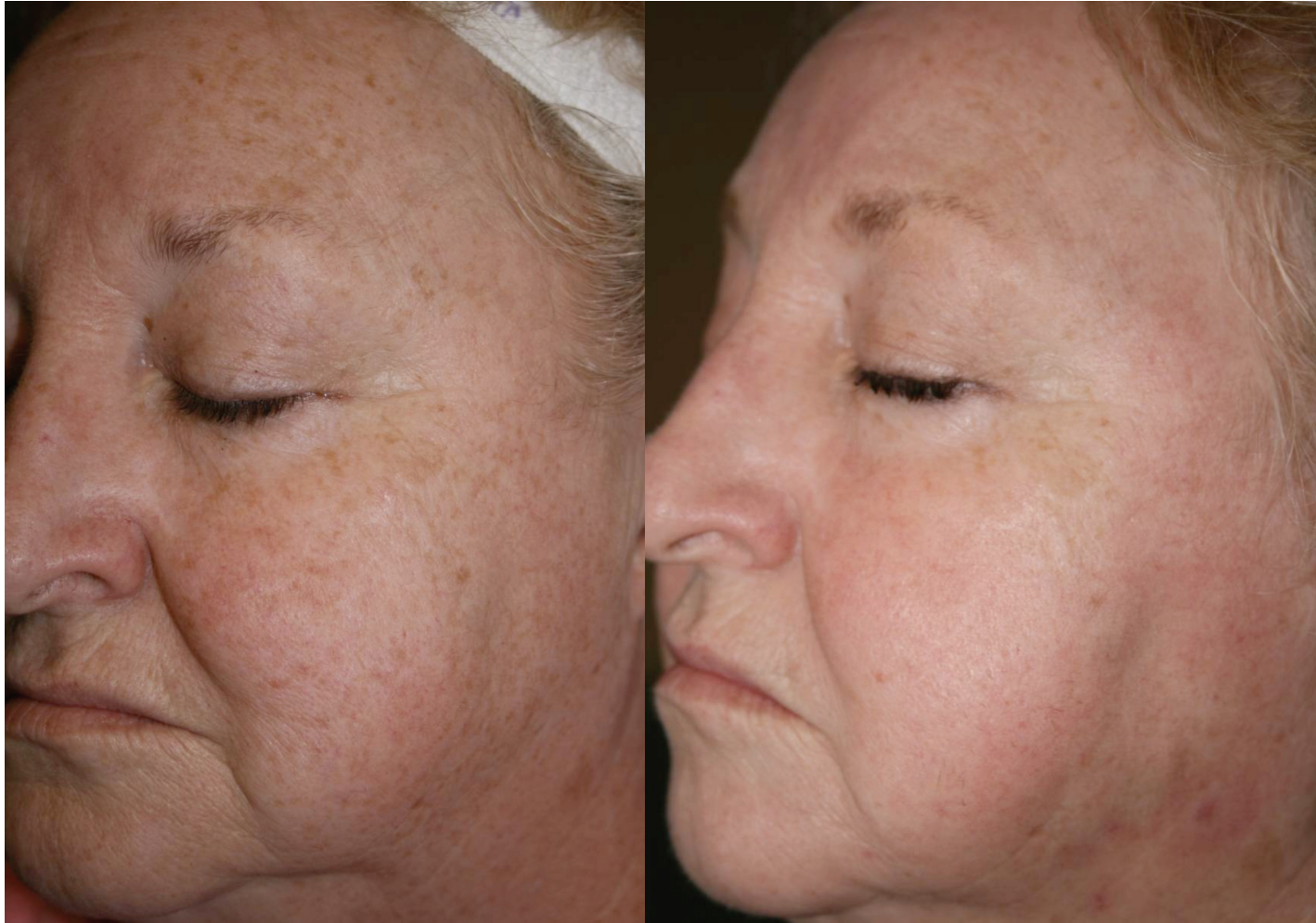

Before

After

# SmartXide DOT Clinical Pictures

---



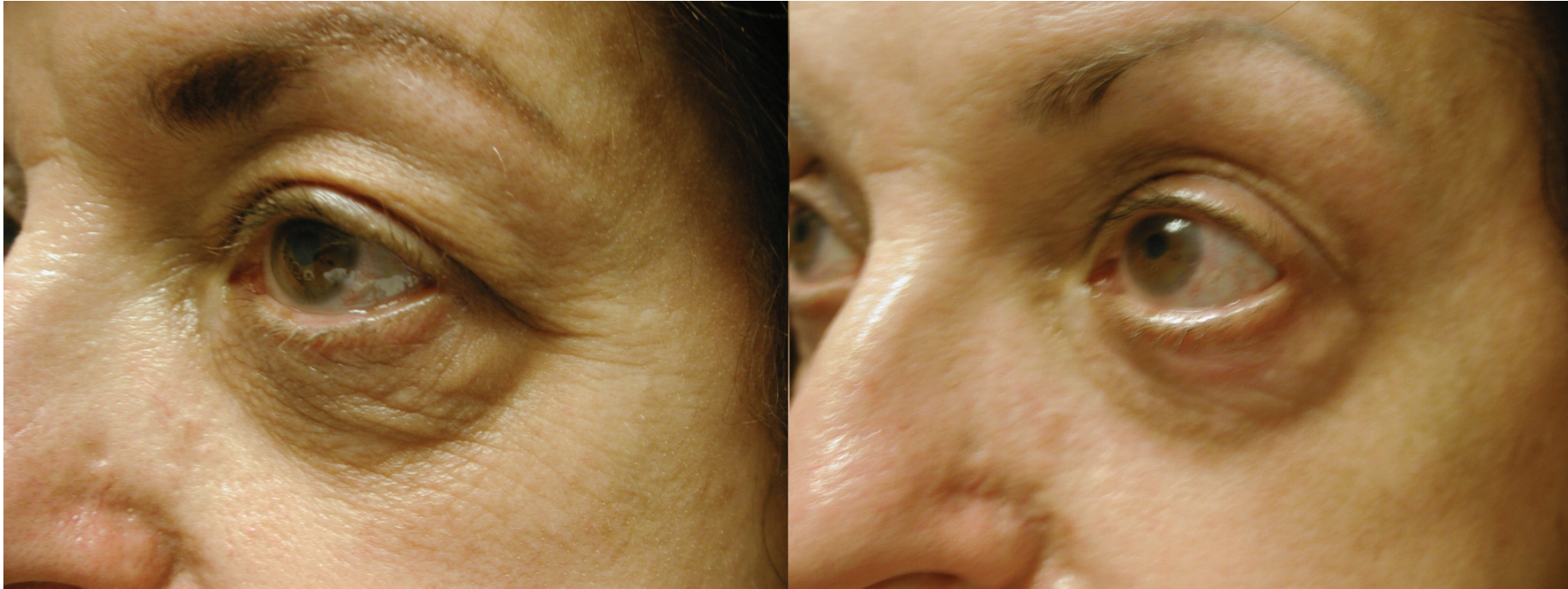

Before

After



# SmartXide DOT Clinical Pictures

---



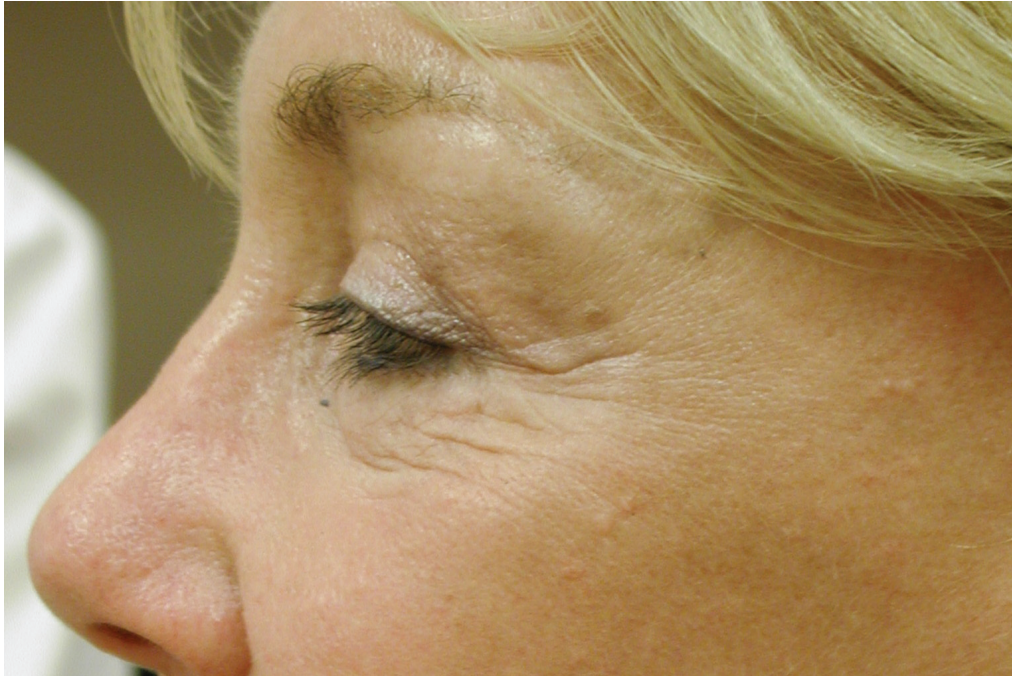

Before



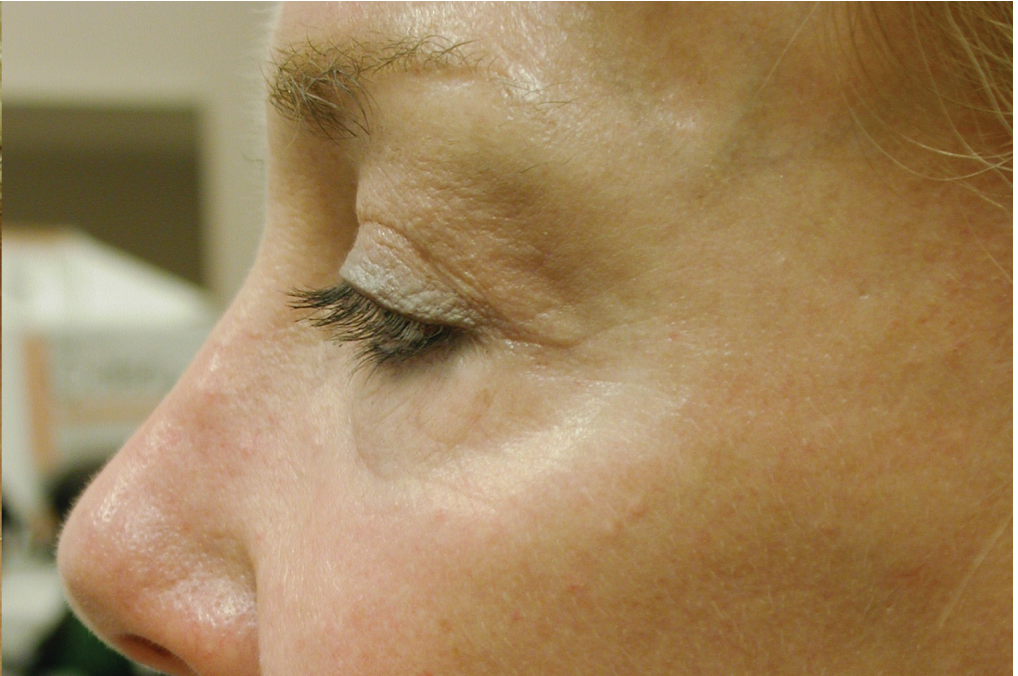

After



# SmartXide DOT Clinical Pictures

---



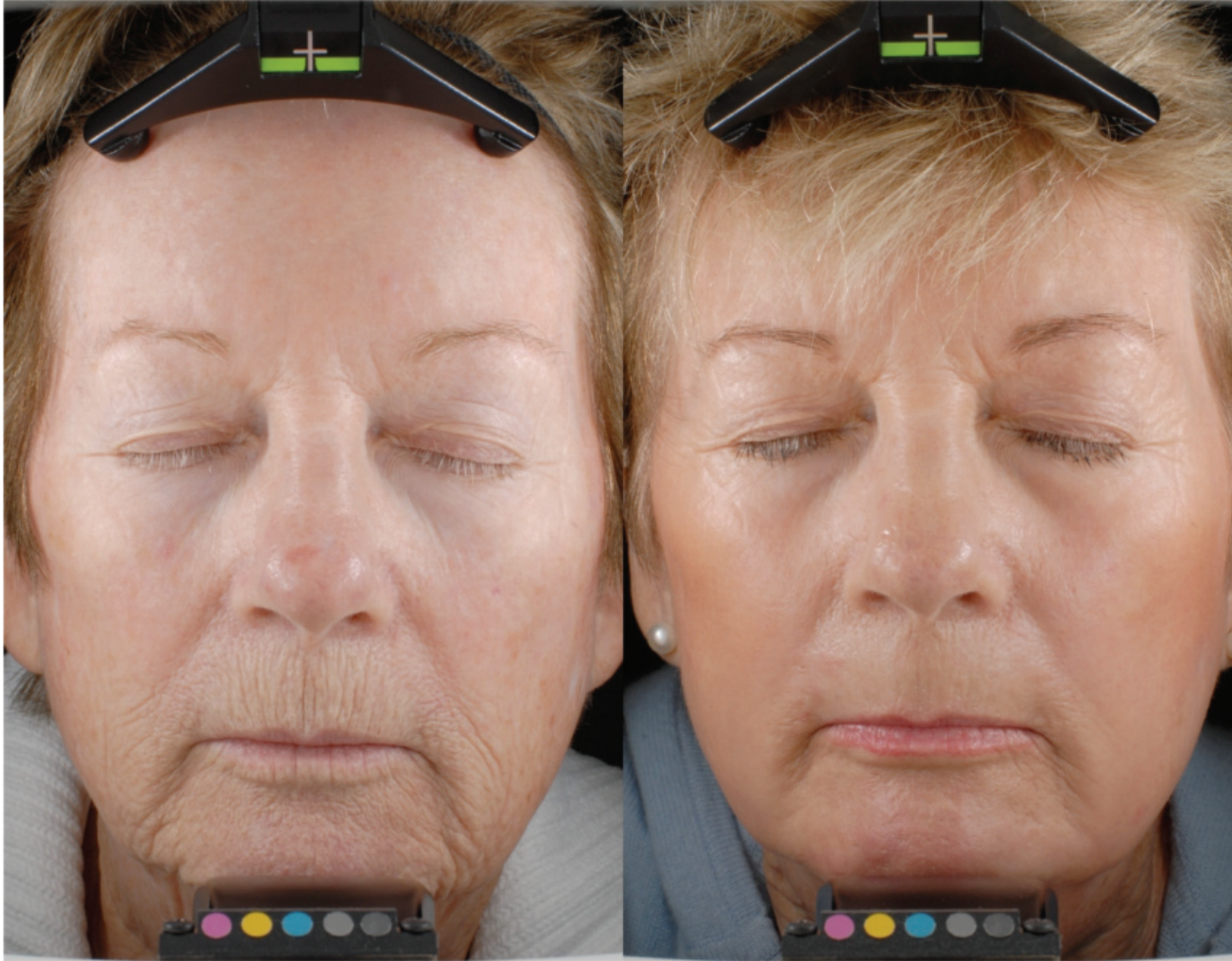

Before

After

# SmartXide DOT Clinical Pictures

---



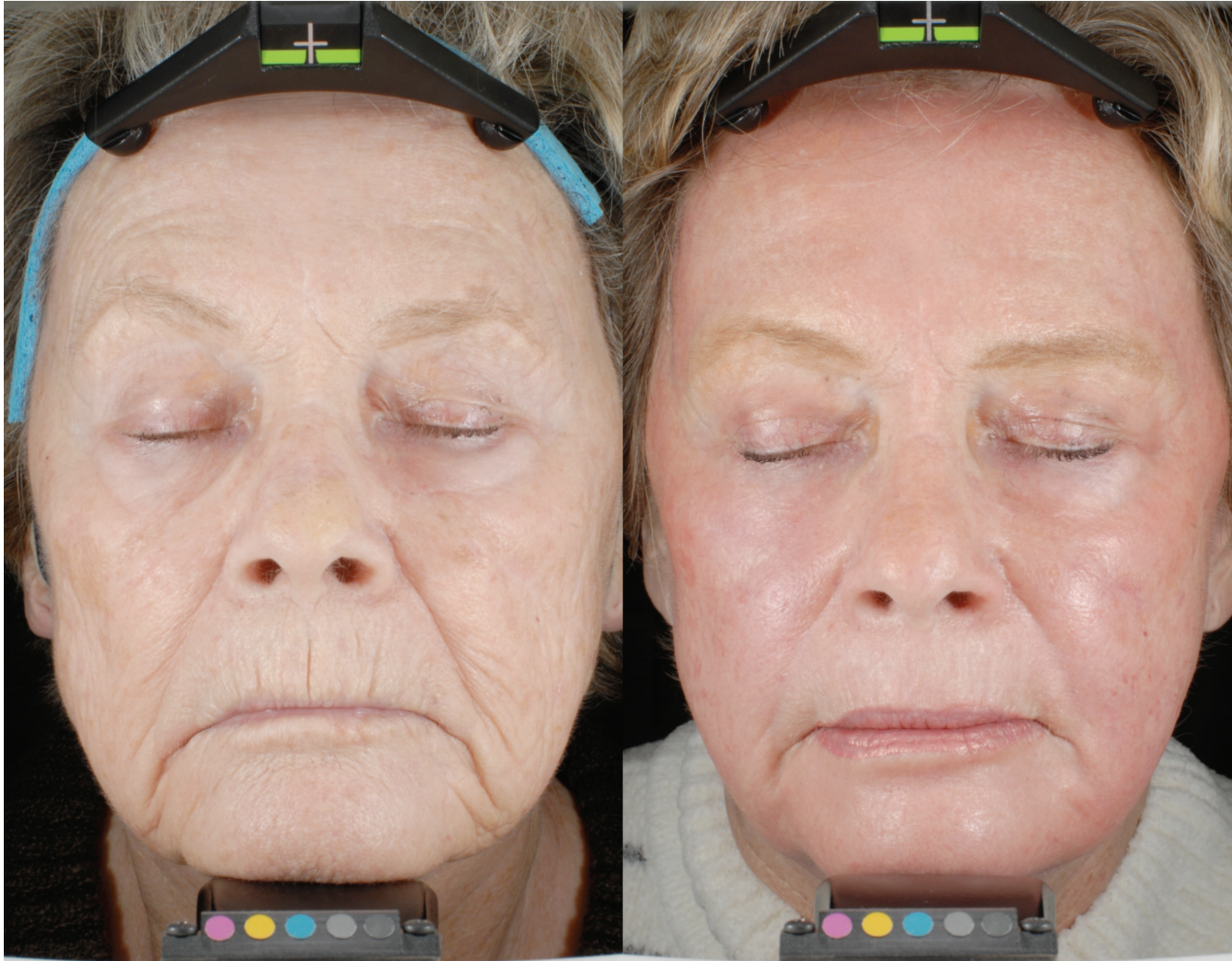

Before

After



# SmartXide DOT Clinical Pictures

---

